# Microanatomical and Hormonal Studies of the Effects of Aqueous *Cannabis sativa* Leaf Extract on the Testis of Adult Wistar Rats

Ignatius Ikemefuna Ozor<sup>1</sup>, Onyinye Mary Ozioko<sup>2</sup>, Uche Sebastine Ozioko<sup>3</sup>, Christian Ejuiwa Mba<sup>2\*</sup>, Ifeanacho Ezeteonu Abireh<sup>3</sup>, Offor Chukwuebuka Blessed<sup>4</sup>

<sup>1</sup>Senior Lecturer, Department of Anatomy, College of Medicine, Enugu State University of Science and Technology, Enugu, Nigeria

<sup>2</sup>Assistant Lecturer, Department of Anatomy, College of Medicine, Enugu State University of Science and Technology, Enugu, Nigeria

<sup>3</sup>Lecturer II, Department of Anatomy, College of Medicine, Enugu State University of Science and Technology, Enugu, Nigeria

<sup>4</sup>Researcher, Department of Anatomy, College of Medicine, Enugu State University of Science and Technology, Enugu, Nigeria

\*Address for Correspondence: Mr. Christian Ejuiwa Mba, Department of Anatomy, College of Medicine, Enugu State University of Science and Technology, Enugu, Nigeria E-mail: <u>dogo4all@yahoo.com</u>

#### Received: 10 Feb 2020/ Revised: 13 May 2020/ Accepted: 28 June 2020

#### ABSTRACT

**Background**: *Cannabis sativa* is a psychoactive drug from the green, leafy *Cannabis* plant used in Asian traditional medicine for the treatment of varieties of diseases including inflammation, nausea, headache, hematochesia, diarrhea and alopecia due to its cannabinoid and tetrahydrocannabinol properties.

**Methods**: Thirty-six adult (36) adult male wistar rats divided into four groups (Groups A, B, C & D) were used for this study. Group A was given normal saline, B 200 mg/kg, C 500 mg/kg & D 800 mg/kg of *C. sativa* orally for 14 days. Ichroma quantitative testosterone method (fluorescence immunoassay) was used to determine testosterone in serum by screening and monitoring androgen levels.

**Results**: Serum testosterone, luteinizing hormone (LH) and follicle-stimulating hormone (FSH) levels decreased significantly (p<0.05) in the experimental groups compared to the control especially for group D (800 mg/kg). Testicular parenchyma showed degeneration of sertoli cells as well as a decrease in spermatogenic cells and sperm motility.

**Conclusion**: Cannabinoid had negative effects on sertoli cells; sperm function and decreases luteinizing hormone, folliclestimulating hormone and testosterone levels in adult wistar rats.

Key-words: C. Sativa, Cannabinoid, Fertility, Hormone, Sertoli cells

# INTRODUCTION

Cannabis, also known as marijuana among other names <sup>[1]</sup> is a psychoactive drug from the Cannabis plant used primarily for medical or recreational purposes <sup>[2]</sup>. The main psychoactive component of cannabis is tetra hydro cannabinol (THC), which is one of the 483 known compounds in the plant <sup>[3]</sup> including at least 65 other

#### How to cite this article

Ozor II, Ozioko OM, Ozioko US, MbaCE, Abireh IE, Blessed OC. Microanatomical and Hormonal Studies of the Effects of Aqueous *Cannabis sativa* Leaf Extract on the Testis of Adult Wistar Rats. SSR Inst. Int. J. Life Sci., 2020; 6(4): 2594-2600.



Access this article online https://iijls.com/ cannabinoids. Cannabis can be used by humans by smoking, vaporizing, ingested as food, or as an extract <sup>[4]</sup>. Cannabis has mental and physical effects on individuals who ingest it ranging from "high", or stoned feeling, general change in thought and perception, difficulty concentrating, impaired short-term memory, altered sense of time, impaired body movement, relaxation <sup>[5]</sup> and a sharp increase in appetite, otherwise known as "munchies". The onset of effects is felt within few minutes when smoked, and about 30 to 60 minutes when cooked and eaten <sup>[6]</sup>. The effects usually last for about two to six hours post-ingestion, depending on the quantity or dose consumed <sup>[6]</sup>. At high doses, mental effects sometimes include psychosis, delusions, hallucinations, paranoia, and ideas of reference, sometimes with anxiety and panic <sup>[7]</sup>. Its physical effects include increased heart rate, difficulty breathing, nausea, and behavioral problems in children whose mothers used cannabis during pregnancy. Shortterm side effects may include a dry mouth, red eyes, and feelings of paranoia or anxiety <sup>[8]</sup>. Long-term adverse include addiction, decreased mental effects may ability in those who started regular use as adolescents, chronic coughing, and susceptibility to respiratory tract infections<sup>[9]</sup>. Heavy, long-term exposure to *C. sativa* may have biologically-based physical, mental, behavioral and social health consequences and maybe "associated with diseases of the liver, lungs, heart, and vasculature" <sup>[10]</sup>.

Drug abuse has been shown to affect gonadal hormones in an unusual physiological phenomenon <sup>[11]</sup> and guite several studies have examined the effects of cannabis smoking on the reproductive system. Cannabis has been reported to cause downregulation of hypothalamicpituitary-gonadal axis, endocrine disruption, and hyperprolactinemia <sup>[12]</sup>. Significant shrinkage of tubular diameter and detrimental changes in the seminiferous epithelium of testis with resulting lowered serum testosterone and pituitary gonadotropins (FSH and LH) levels at low doses <sup>[13]</sup>. Grossman <sup>[14]</sup> reported that *Cannabis* affects 'swimming behaviour' of sperm but the fertility effects associated with Cannabis is unclear. Therefore this work is aimed at investigating the histochemical effects of aqueous C. sativa leaf extract on the testis of adult wistar rats.

## MATERIALS AND METHODS

**Plant Materials-** The leaves of the plant, *C. sativa* were harvested from plants grown in Kwale, Delta State, Nigeria with approval of the National Drug Law Enforcement Agency (NDLEA). The leaves were identified by a crop scientist (Dr. Ejike Ikenganyia) of the Department of Agronomy and Ecological Management, Faculty of Agriculture and Natural resources Management, Enugu State University of Science and Technology, Agbani, Enugu, Nigeria on October 2019.

**Preparation of** *Cannabis* **extract-** The sample was dried in air for 7 days and after complete drying was crushed in the form of fine powder with a super Sony Japan electric blender. 200 g of dried plant extract was immersed in 2000 mls of water and was evaporated with a Soxhlet extractor to yield 21.2 g of gel extract, which was stored at room temperature until ready for use.

Animal management and grouping- Thirty-six (36) adult male wistar rats weighing between 220 to 250 g were used for the study and were kept in a plastic cage with iron nettings. They were placed in a well ventilated standard room with twelve hours light and twelve hours darkness. The animals were acclimatized for two weeks before the commencement of administration. During this period, the animals were observed to ensure that they were disease-free and were fed with rat chows, given water ad libitum, at an ambient temperature range of 25–27 maintained at 50% humidity. The animals were weighed with an electronic weighing balance before the commencement and termination of the administration of cannabis. Animals were divided into four groups (A, B, C and D) with nine (9) rats in each.

**Animal Treatment/administration**- Group A received normal saline, group B received 200 mg/kg of cannabis, group C received 500 mg/kg, while group D received 800 mg/kg of cannabis daily between 8.00–11.00 hours for fourteen (14) consecutive days. Route of administration was via oral.

Groups	Dosage of cannabis	Duration		
Α	Normal saline	14		
В	200 mg/kg	14		
С	500 mg/kg	14		
D	800 mg/kg	14		

#### Table 1: Animal grouping and administration

**Collection of Tissues-** Twenty four (24) hours after the last day of administration, the animals were weighed, anesthetized with ketamine (80 mg/kg IP) and xylazine (11 mg/kg IP) and blood sample was taken by cardiac puncture within seventeen (17) minutes. The testis was then removed and preserved in 10% buffered formalin for 48 hours.

**Biochemical analysis (Hormonal Assay)**- The collected blood was allowed to clot and the serum put in a test tube and centrifuged at 300 rev per minute. The supernatants were collected with the aid of a pasteur pipette as sample.

Ichroma quantitative testosterone method (fluorescence immunoassay) was used to determine testosterone, follicle stimulating hormone and Luteinizing hormone levels in serum <sup>[19]</sup>. Testosterone is used as an aid in the screening and monitoring of androgen level.

**Statistical Analysis-** Statistical testing was carried out using SPSS version 23, with P≤0.05 as level of significance. Newman-Keuls Multiple comparison test was used to compare measurability between experimental groups and control group (one way ANOVA).

Amscope 5.0 digital microscope was used to make the micrographs after processing the testis in the histology laboratory.

**Ethical Approval-** The study was carried out by the principles of laboratory animal care and standard experimental procedures. It was approved by The Ethical Committee of College of Medicine, Enugu State University of Science and Technology, Enugu, Nigeria.

### RESULTS

Table 2 shows how the consumption of *C. sativa* affected the secretion of hormones across groups. The group administered with 800 mg/kg of *C. sativa* had the lowest

hormonal secretion level. Thus, cannabis extracts reduced testosterone, FSH and LH levels.

Table 2: Showing the distribution of effect of C. sativa on the testicular hormones

	Control	200 mg/kg	500 mg/kg	800 mg/kg	p-value
Testosterone (mµ/ml)	2.16±0.08	1.82±0.10	1.48±0.10	1.23±0.03	0.00
LH (mµ/ml)	2.50±0.05	1.89±0.02	1.02±0.04	0.40±0.06	0.00
FSH (mµ/ml)	1.62±0.07	1.08±0.04	0.49±0.01	0.29±0.02	0.00

There was a decrease in levels of testosterone, LH and FSH across experimental groups compared to the control group. Not statistically significant. Fig. 1 shows that the graphical representation among the relationship between the rate of Testosterone, FSH and LH levels

secreted across the groups given various doses of *C. sativa* and comparing it to the control group. Hormonal levels reached a peak of reduction at 800 mg/kg of *C. sativa*.

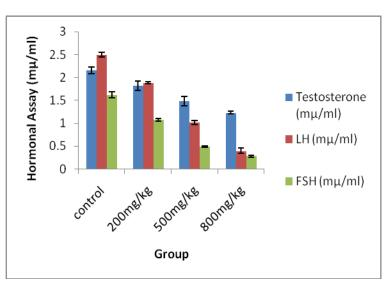

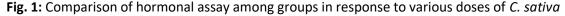

Serum testosterone, FSH and LH decreased significantly among the experimental groups compared to the control

as doses increased (P<0.05), one-way ANOVA shown in Fig. 2.

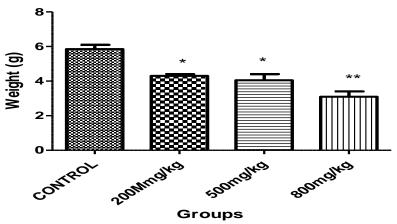

# weight of Testis

Fig. 2: Testicular weight: Newman-Keuls Multiple comparison test between experimental groups and control group with P≤0.05 (one way ANOVA)

There was a significant difference between the weight of the testis between the control group and all the experimental groups. Level of comparison of weight difference of testis between the control and group D (800 mg/kg of *C. sativa*) was higher than groups B (200 mg/kg) and C (500 mg/kg). P=0.0085 (statistically significant).

# **Histological findings**

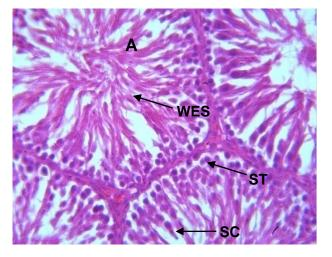

**Fig. 3:** Photomicrograph of A control section of testis (x400)(H/E) shows normal testicular architecture with seminiferous tubule that lined with sertoli cell (SC) and well-enhanced spermatogenesis (WES).The overall feature appears normal H&E x100

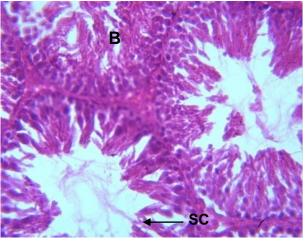

**Fig. 4:** Photomicrograph of B2 section of testis administered with 200 mg/kg marijuana for 2 weeks (x400)(H/E) shows mild to moderate damage on the spermatogenic area with mild arrest of spermatogenesis (MAS) H&E x100

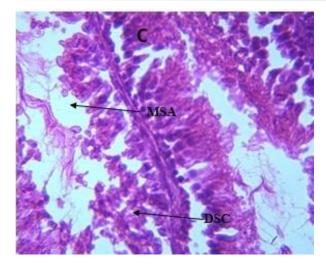

**Fig. 5:** Photomicrograph of CT section of testis administered with 500 mg/kg marijuana for 2 weeks (x400)(H/E) shows moderate damage on the testicular tissue with moderate degeneration of sertoli cell (DSC) and moderate spermatogenic arrest (MSA) H&E x100

# DISCUSSION

This study investigated the biochemical, morphological and histological effect of C. sativa on the testis of albino wistar rats. Testosterone, follicle-stimulating and luteinizing hormone levels were checked. In this study, C. sativa extract caused significant decrease in hormonal levels (p<0.05), when compared with the control in all the hormones assayed, testosterone (2.16±0.08, 1.23±0.03), luteinizing hormone (2.50±0.05, 0.40±0.06) and follicle-stimulating hormone (1.62±0.07, 0.29±0.02) especially at 800 mg/kg. This may be due to the temporary impairment of cannabinoids in the pituitary function reflected in decreased LH and FSH levels and hence reduced testosterone levels. The decreased serum concentrations of testosterone and LH in our findings, was consistent with results of findings from Elazeem et al. [11] and also concurs with studies of Adu [15] and Kolodny <sup>[16]</sup>. The decrease in testosterone could be attributed to inhibition of the gonadotrophin releasing hormone in the hypothalamus by 9-tetrahydrocan nabinol (THC) <sup>[17]</sup>. Thus, 800 mg/kg of C. sativa caused significant decrease in hormonal level in serum.

*C. sativa* extracts also had significant effects in the weight distribution of the testis of animals used for this study. Fig. 2 revealed that the weight of the testis of animals in group D (800 mg/kg) reduced drastically (SEM±3.1 g) against the weight of the control group (SEM±5.85).

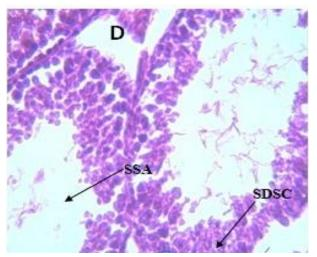

**Fig. 6:** Photomicrograph of DL section of testis administered with 800 mg/kg marijuana for 2 weeks (x400)(H/E) shows severe damage on the with degeneration of sertoli cell (DSC) and sever spermatogenic arrest (SSA) H&E x100

That of group B (200 mg/kg) weighed an average of ±4.3, while that of group C (500 mg/kg) weighed an average of ±4.03. Payne and his group of researchers conducted a research on effects on *C. sativa* extract on sperm parameters and testis and also observed that there was slight decrease in testicular weight of wistar rats used for the study <sup>[18]</sup>.

Histological findings showed that 500 mg/kg and 800 mg/kg of *C. sativa* caused cellular damages in the spermatogenic area of the seminiferous tubules of the testis of adult wistar rats as revealed by Fig. 5 and 6. Also, sertoli cell population was reduced in the germinal epithelium of the seminiferous tubules as shown in Fig. 6 administered with 800 mg/kg of *C. sativa*. In the study of Mandal and Nas <sup>[13]</sup>, this was a prognosis of testicular regeneration and is consistent with the histological findings of a significant reduction in tubular diameter and detrimental changes in the seminiferous epithelium of the testes, resulting in lower serum testosterone and pituitary gonadotropin (LH and FSH) levels in the study.

## CONCLUSIONS

The present research has shown that *C. sativa* has an adverse effect on the serum concentration of gonadotrophic hormones and also reduced sperm population in the germinal area of the seminiferous tubules of the testis of adult wistar rats. This exposure of an individual to *C. sativa* could lead to a significant

reduction of testosterone levels and subsequently cause sertoli cells dysplasia. Thus, could lead to sub-fertility issue in a man. Also, testicular weight reduction in animals used for this study indicates effects of ingestion of *C. sativa* extracts and finally corroborating that extract can has significant effect on testicular weight, which constitutes part of the total body weight of an individual. Thus, can resultantly contribute to body weight loss, hence more research should advocate screening of gonadal hormones among acute drug abusers in addition to other metabolic and psychiatric support. Further studies should also be carried out on any possible effect of *C. sativa* on the interstitial cells of the testis.

# **CONTRIBUTION OF AUTHORS**

Research concept- Dr. Ignatius Ikemefuna Ozor

Research design- Dr. Ignatius Ikemefuna Ozor, Onyinye Mary Ozioko, Uche Sebastine Ozioko, Christian Ejuiwa Mba, Dr. Ifeanacho Abireh, Offor Chukwuebuka Blessed Supervision- Dr. Ignatius Ikemefuna Ozor

Materials- Dr. Ignatius Ikemefuna Ozor, Dr. Ifeanacho Abireh

**Data collection-** Dr. Ignatius Ikemefuna Ozor, Christian Mba

**Data analysis and Interpretation-** Dr. Ignatius Ikemefuna Ozor, Christian Mba

**Literature search-** Dr. Ignatius Ikemefuna Ozor, Offor Chukwuebuka Blessed, Uche Ozioko

Writing article- Dr. Ignatius Ikemefuna Ozor, Onyinye Mary Ozioko, Uche Sebastine Ozioko, Christian Ejuiwa Mba, Ifeanacho Ezeteonu Abireh, Offor Chukwuebuka Blessed

**Critical review-** Dr. Ignatius Ikemefuna Ozor, Dr. Ifeanacho Abireh

**Article editing-** Dr. Ignatius Ikemefuna Ozor, Christian Mba, Ozioko Onyinye

Final approval- Dr. Ignatius Ikemefuna Ozor

## REFERENCES

- Ruiz P, Strain EC. Substance Abuse: A Comprehensive Textbook. Lippincott Williams & Wilkins, 2011; pp. 214.
- [2] Vij K. Textbook of Forensic Medicine and Toxicology: Principles and Practice. Elsevier India. 2011; pp. 672.
- [3] Russo EB. Cannabis and Cannabinoids:Pharmacology, Toxicology, and TherapeuticPotential. Routledge, 2013; pp. 28.

- [4] Newton DE. Cannabis sativa: a reference handbook.
  Santa Barbara, Calif., ABC-CLIO. 2013; pp. 7; ISBN 9781610691499.
- [5] Osborne GB, Fogel C. Understanding the motivations for recreational cannabis sativa use among adult Canadians. Substance Use & Misuse, 2009; 43: 539– 72. doi: 10.1080/10826080701884911.
- [6] Riviello RJ. Manual of forensic emergency medicine: a guide for clinicians. Sudbury, Mass. Jones and Bartlett Publishers: 2010; pp. 41.
- [7] D'Souza DC, Sewell RA, Ranganathan M. Cannabis and psychosis/schizophrenia: human studies. Eur Arch Psychiatry Clin Neurosci., 2009; 259 (7): 413-31. doi: 10.1007/s00406-009-0024-2.
- [8] Crippa JA, Zuardi AW, Martín-Santos R, Bhattacharyya S, Atakan Z, et al. Cannabis and anxiety: a critical review of the evidence. Human Psychopharmacol., 2009; 24(7): 515-23. doi: 10.1002 /hup.1048.
- [9] Commonly used Drugs Charts: Cannabis sativa (Cannabis). NIDA, US National Institutes of Health. 22 July, 2019, https://www.drugabuse.gov/drugtopics/commonly-used-drugs-charts.
- [10]Gordon AJ, Conley JW, Gordon JM. Medical consequences of *Cannabis sativa* use: a review of current literature. Curr Psychiatry Rep., 2013; 15(12): 419. doi: 10.1007/s11920-013-0419-7.
- [11]Elazeem RA, Modawe G, Abdelrahman SF. Assessment of serum luteinizing hormone, folliclestimulating hormone and testosterone level among some Sudanese people; Marijuana abuse people. Sch Bull., 2015; 1(6): 148–50.
- [12]Alagbonsi IA, Olayaki LA. Ameliorative effect of combined melatonin and vitamin C on *Cannabis sativa*-induced reproductive hormonal toxicity. J Afr Assoc Physiol Sci., 2016; 4(1): 14–24.
- [13] Mandal TK, Das NS. Testicular toxicity in cannabis extract treated mice: association with oxidative stress and role of antioxidant enzyme systems. Toxicol Ind Health, 2010; 26(1): 11–23.
- [14]Berkow R, et al. The Merck manual of medical information (Home edition). Merck Research Laboratories, 1997.
- [15] Adu E, Popoola O, Adikema N. Serum testosterone level in Nigerian *Cannabis sativa* and cigarette smokers. Afr. J. Cell Path., 2014; 2(3): 35–39.

- [16]Kolodny RC, Masters WH, Kolodner RM, Toro G. Depression of plasma testosterone levels after chronic intensive marihuana use. N Eng J Med., 1974; 290(16): 872–74.
- [17] Meccariello R, Chianese R, Fasano S, Pierantoni R. Endocannabinoids and kisspeptins: two modulators in fight for the regulation of GnRH activity. Gonadotropin IntechOpen., London, UK, 2013.
- [18] Payne KS, Mazur DJ, Hotaling JM, Pastuszak AW. Cannabis and male fertility: A systematic review. J Urol., 2019; 202(4): 674–81. doi: 10.1097/ ju.00000000000248.
- [19]Bolodeoku J. The Accuracy Performance of the Point of Care Test (POCT) Boditech I-CHROMA™ Testosterone Method using External Quality Assessment Schemes: RIQAS and UKNEQAS. Am J Bio Sci Res., 2019; 4(6): 000859.

#### **Open Access Policy:**

Authors/Contributors are responsible for originality, contents, correct references, and ethical issues. IJLSSR publishes all articles under Creative Commons Attribution- Non-Commercial 4.0 International License (CC BY-NC). <u>https://creativecommons.org/licenses/by-nc/4.0/legalcode</u>